frame less stereotaxis
positioning
co-recording TC centering and cone beam CT





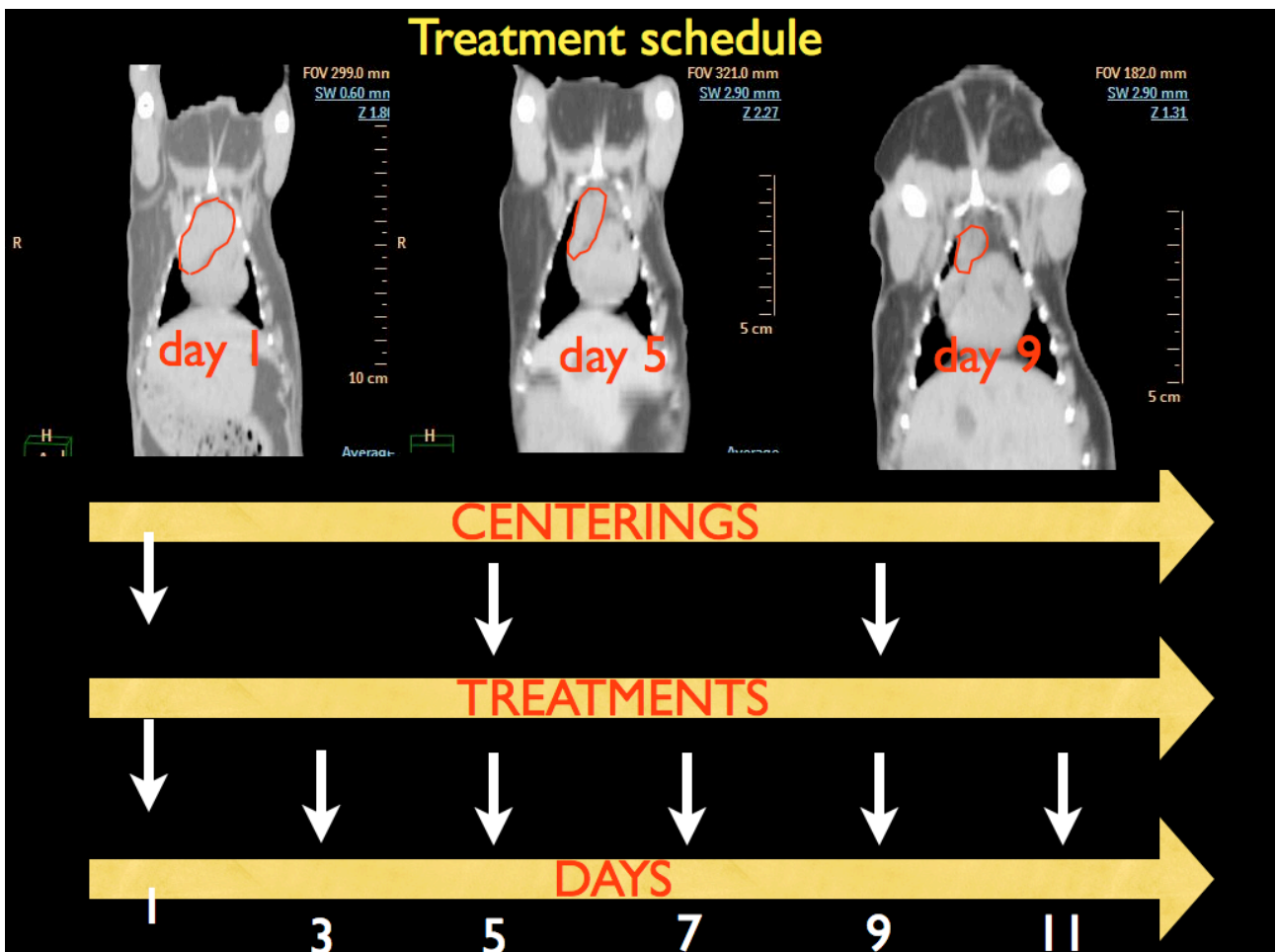

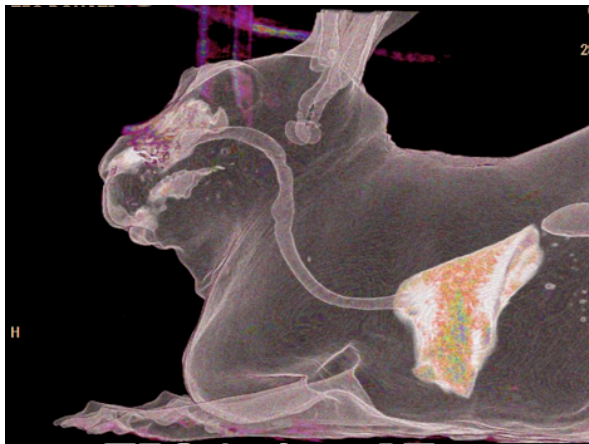

TEO before-RT



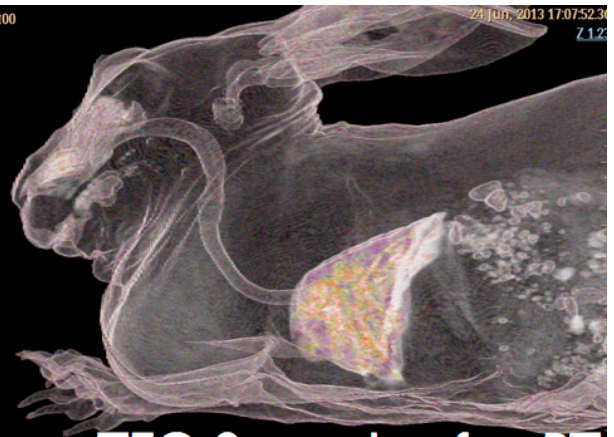

TEO 8 months after-RT

